Case Report

Solitary Eosinophilic Granuloma in the Lumbar Spine: Case Report

Mohammad Ali Fazeli, Mohammad Reza Shahmohammadi, Zahra Janamiri, Reza Jalili Khoshnood, Hamed Javadian

Functional Neurosurgery Research Center, Shohada Tajrish Hospital, Shahid Beheshti University of Medical Sciences, Tehran, Iran

ABSTRACT

A case of a 3-year-old patient with osteolytic lesion in the lumbar region is presented. The clinic-radiological suspicion was infection, primary or metastatic tumor of spine. Subsequently, a CT guided biopsy proved an eosinophilic granuloma of bone. Following medical treatment after two month, there was improvement in patient medical status.

Keywords: Eosinophilic Granuloma; Inflammation; Tumor

ICNSJ 2016; 3 (3) :170-173

www.journals.sbmu.ac.ir/neuroscience

Correspondence to: Mohammad Ali Fazeli, MD, Functional Neurosurgery Research Center, Shohada Tajrish Hospital, Shahid Beheshti University of Medical Sciences, Tehran, Iran; Email: ma.ali.fazeli@gmail.com Tel: 09155254924 **Received:** September 28, 2016 **Accepted:** August 25, 2016

INTRODUCTION

Eosinophilic granuloma of bones is the modest and commonest presentation of Histiocytosis-X malady ¹. It affects male children in more than 90% of the cases. The lesion frequently presents as a solitary one and is located in flat and long bones, the vertebral spine and the skull. Inflammation, autoimmunity and loss of controlled proliferation of Langerhans cells are considered causes. This benign tumor is usually asymptomatic or may act as a palpable, tender mass over the involved bone. Uncommonly it results in epidural hematomas, suppression of bone marrow and pathological properties. When at skull, headache, neurological symptoms, chronic mastoiditis and exophthalmos may be related presentations². The diagnosis is based on the detection of the lesion with roentgenography, CT, MRI, scintigraphy and is set via histological evaluation after excision or guided biopsy. Eosinophilic granuloma can improve without treatment while passage from childhood to adulthood. If not, the recommended treatment is the surgical curettage of the tumor or local infusion of cortisone. Chemotherapy, radiotherapy and systemic use of cortisone are successful for multiple bone lesions³.

We present a 3-year-old girl who developed eosinophilic granuloma at the vertebral body without having any previous history of bone tumors.

CASE PRESENTATION

A 3-year-old girl was admitted to our hospital with complain of acute pain due to falling down as a result of weakness in lower limbs. She was previously healthy and the laboratory studies were normal. No fever, elevated regional temperature nor lymphadenopathy was detected. The physical and neurological examination revealed lower limbs weakness and tender point in L2 and L3 level. There were no numbness, or remarkable abnormal tendon reflexes and muscular tone. On physical examination pressure over the spinus process of L2 and L3 produced acute pain. In Blood examination no pathological findings detected and erythrocyte sedimentation rate was normal.

MRI of the spine was performed. The vertebral body of L2 showed isointensity on T1- and T2-weighted images. The adjacent discs were normal in shape and signal intensity, and there was no appearance of perilesional soft tissue edema. CT scan revealed an osteolytic lesion of the vertebral body (Figure 2). Plain radiography of lumbar show L2 body collapse (Figure 3).

On the basis of the radiological features, there was a high possibility of a neoplastic lesion. A CT-guided needle biopsy of the L2 vertebral body was carried out. Histopathology exhibited proliferation of Langerhans cells with eosinophilic cytoplasm and round to oval neucli arranged in sheets, with some eosinophils, lymphocytes

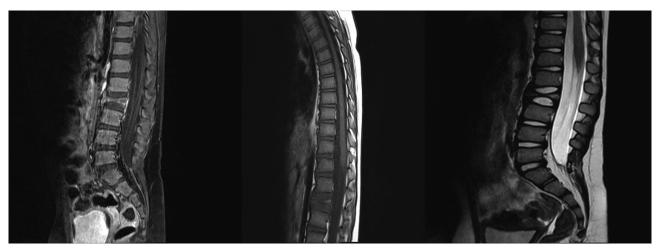

Figure 1. The vertebral body of L2 showed isointensity on T1-weighted and T2-weighted images.

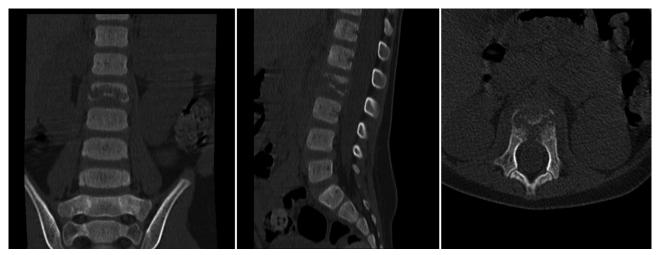

Figure 2. Osteolytic bone lesion. Neural arches are not affected, disc spaces are normal with normal intervertebral disc space without kyphosis.

and plasma cells that replaced hematopoietic elements (Figure 4). Immunohistochemistry confirmed Langerhans cell histiocytosis with diffuse immunoreactivity of S-100 and CD68. The patient received only medical treatment and in follow up two month later medical condition was improved.

DISCUSSION

Eosinophilic granuloma is one of the most uncommon bone tumors responsible for less than 1% of them. In 90% of the reported cases it affects children less than ten. There is an evident predilection to males $(2:1)^4$. It usually presents as a monostatic lesion at flat and long bones $(70\%)^5$, and the skull and the vertebral spine. However in this girl it presented as solitary lesion in lumbar spine that is less common. A unique cell, the Langerhans cell is detective ⁶. It includes Birbeck granules whose role is yet unrevealed. Eosinophils, lymphocytes, fibroblasts and foam cells may be also discovered but none of them are pathognomonic. The only definitive immunological marker is the OKT6 while the common S-100 protein is frequently positive as well ⁷. Eosinophilic granuloma can be asymptomatic or present as local swelling, pain or tenderness. Based on the site of the tumor, it may result in neurological symptoms such as numbness, limping, fracture, loosening of teeth, otitis media⁸ or exophthalmos. A hematoma in skull after a mild injury is a usual presentation ⁹. No fever or other signs of inflammation have been reported. The blood tests display rise of leucocytes and eosinophils in about 7% of the cases ¹⁰. Erythrocyte sedimentation rate is more than the normal levels. The tumor's material is sterile but there have been reports about the existence of staphylococcus and streptococcus¹¹.

Radiological imaging of eosinophilic granuloma is essential to detect tumor activity and nature. Plain

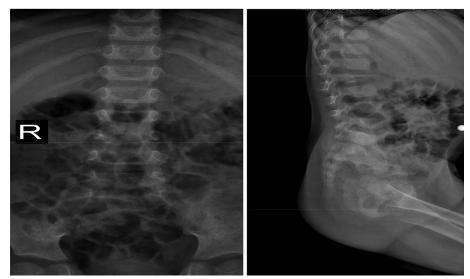

Figure 3. Plain radiography revealed uniform collapse of vertebral body.

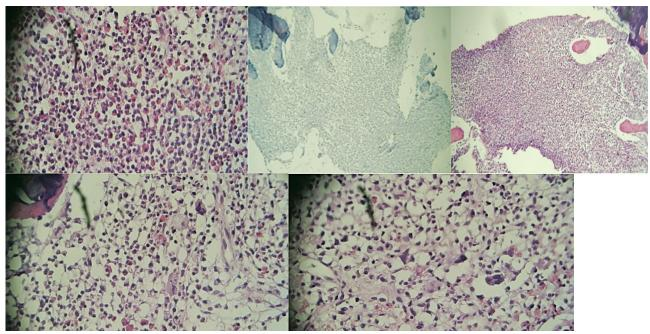

Figure 4. Histopathology exhibited proliferation of Langerhans cells with eosinophilic cytoplasm and round to oval neucli arranged in sheets.

radiograph exhibits its size and borders. The cortex of the affected bone may be seen as thin, eroded or thickened because of new bone generation ¹². Mainly at skull there may be one or multiple osteolytic oval defects with regular or irregular borders. CT and MRI show the precise size and borders of the tumor as well as the location of the surrounding tissues and a probable hematoma ¹³. Radionuclide bone scan with technetium, gallium or thallium display an enhancing mass and easily detect other foci or recurrence points. Ultrasound is only carried out for guided biopsies. Diagnosis is based on histological evaluation.

The etiology of eosinophilic granuloma stays unknown but newly there have been some theories. The strongest ones are inflammatory processes, autoimmune disorders and an out of control proliferation of Langerhans cell ¹⁴.

Eosinophilic granuloma does not result in malignant transformation. If it expands elsewhere is called Hand-Schuller-Christian disease and may present as diabetes insipidus, cerebellar, hypothalamic and with other central nervous system symptoms. The prognosis is estimated based on the age of diagnosis and the number of foci. This tumor may improve without treatment but there is probability of relapsing during the first year after diagnosis. Thus, even after surgical curettage a careful follow-up must be considered. If a secondary lesion seen then chemotherapy or further excision have to be performed ¹⁵. In our case solitary involvement of lumbar spine as a region that less affected especially in a girl is interesting.

REFERENCES

- Chada M, Agarwal A, Agarwal N, Singh MK: Solitary eosinophilic granuloma of the radius. An unusual differential diagnosis. ActaOrthop Belg. 2007;73:413-417.
- Yang JT, Chang CN, Lui TN, Ho YS. Eosinophilic granuloma of the skull-report of four cases. Changgeng Yi XueZaZhi. 1993;16(4):257-262.
- Rawlings CE, Wilkins RH. Solitary eosinophilic granuloma of the skull. Neurosurg. 1984;15(2):55-161.
- 4. Ando A, Hatori M, Hosaka M, Hagiwara Y, Kita A, Itoi E. Eosinophilic granuloma arising from the pelvis in children: a report of three cases. Upsala J Med Sci. 2008;113(1):209-216.
- Monroc M, Pointe HD, Haddad S, Josset P, Montage JP. Soft tissue signal abnormality associated with eosinophilic granuloma: correlation of MR imaging with pathologic findings. PediatrRadiol. 1994;24:328-332.

- Sai S, Fujii K, Masui F, Kida Y. Solitary eosinophilic granuloma of the sternum. J Orthop Sci. 2005;10:108-111.
- Huvos AG: Bone tumors: Diagnosis, treatment and prognosis. 1991, Philadelphia: W.B. Saunders, 695-706. 2
- David R, Oria RA, Kumar R, Singleton EB, Lindell MM, Shirkhoda A, Madewell JE. Radiologic features of eosinophilic granuloma of bone. AJR. 1989;153:1021-1026.
- Martinez-Lage JF, Bermudez M, Martinez-Barba E, Fuster JL, Poza M. Epidural hematoma from a cranial eosinophilic granuloma. Child's Nerv Syst. 2002;18:74-76.
- Dundon CC, Williams HA, Laipply TC. Eosinophilic Granuloma of Bone. Radiol. 1946;47:433.
- 11. Fowles JV, Bobechko WP. Solitary eosinophilic granuloma in bone. J Bone Joint Surg. 1970;52:238-243.
- Hunter T. Solitary eosinophilic granuloma of bone. J Bone Joint Surg. 1956;38:545-557.
- Puertas EB, Milani C, Chagas JC, de Oliveira VM, dos Santos FP, Wajchenberg M, et al. Surgical treatment of eosinophilic granuloma in the thoracic spine on patients with neurological lesions. J Pediatr Orthop B. 2003;12(5):303-306.
- Haouimi AS, Al-Hawsawi ZM, Jameel AN. Unusual location of eosinophilic granuloma. Saudi Med J. 2004;25(10):1489-1491.
- 15. Flores LG, Hoshi H, Nagamachi S, Ohnishi T, Watanabe K, Fukiyama, Nao IN, Sawada A. Thalliium-201 uptake in eosinophilic granuloma of the frontal bone: comparison with Technetium-99m-MDP imaging. J Nucl Med. 1995;36(1):107-110.