

CASE REPORT

Neuropsychiatric Symptoms as The First Manifestation of Juvenile Systemic Lupus Erythematosus: A Complicated Case with Klinefelter's Syndrome

How to Cite This Article: Shiari R, Hassase Yegane M, Farivar S, Javadi Parvaneh V, Mirjavadi SA. Neuropsychiatric Symptoms as The First Manifestation of Juvenile Systemic Lupus Erythematosus: A Complicated Case with Klinefelter's Syndrome. *Iran J Child Neurol.* 2014 Winter; 8(1):62-65.

Reza SHIARI MD, PhD¹,
Mehrnoush HASSASE YEGANE
MD¹,
Shirin FARIVAR PhD²,
Vadood JAVADI PARVANEH MD¹,
Seyed Alireza MIRJAVADI MD¹

1. Department of Paediatric Rheumatology, Shahid Behshiti University of Medical Sciences, Mofid Children's Hospital, Tehran, Iran.

2. Department of Genetics, Faculty of Biological Science, Shahid Beheshti University, GC, Tehran, Iran.

Corresponding Author:

Shiari R. MD, PhD

Shariati Ave, Department of Paediatric Rheumatology, Mofid Children's Hospital, Tehran- Iran
Tel: +98 21 22227033
Fax: +98 21 22227033
Email: shiareza@yahoo.com

Received: 17-Oct-2013

Last Revised: 11-Nov-2013

Accepted: 10-Dec-2013

Abstract

Systemic Lupus Erythematosus (SLE) is an autoimmune, multisystem disorder with various manifestations. There are limited reports on the neuropsychiatric findings as the first manifestation of SLE in children. Herein, we report a 14-year-old Iranian boy with a two-year history of cognitive dysfunction and behavioural problems as well as a recent history of epistaxis. The patient work-up ended with a diagnosis of Klinefelter's syndrome associated with juvenile SLE. Patients with Klinefelter's syndrome may exhibit behavioural problems and psychological disease. These psychiatric disorders could be complicated with lupus in children. In fact, psychiatric symptoms may occur as the first manifestation of juvenile SLE. Specially, if accompanied with Klinefelter's syndrome. We suggest the diagnosis of SLE must be considered in all children with neuropsychiatric manifestations.

Keywords: Juvenile Systemic Lupus Erythematosus; Klinefelter's syndrome; Cognitive Dysfunction; Neuropsychiatric.

Introduction

Systemic Lupus Erythematosus (SLE) is an autoimmune, inflammatory disorder affecting multiple organ systems (1). The nervous system is affected in more than half of all patients during the course of the disease, both in children and adults, and its involvement is associated with a worse prognosis and more cumulative damage (2, 3). Neuropsychiatric Lupus (NPSLE) manifestations can occur in the absence of either serologic activity or other systemic disease manifestations (4). Patients with Klinefelter's syndrome (KFS) show a higher percent of SLE diseases than the normal population (5). On the other hand, psychiatric disorders involving anxiety, depression, neurosis, and psychosis are more common in this group than in the general population (6). SLE may be the first presenting symptom of Klinefelter's syndrome and lead to a diagnosis of the disease (7). Herein, we present a case with Klinefelter's syndrome and psychiatric disorders. In due course, this patient exhibited clinical features of SLE and was diagnosed with a case of neuropsychiatric lupus associated with KFS.

Case presentation

A fourteen year-old Iranian boy who suffered from headaches and lethargy for two years was admitted to Mofid Children's Hospital. During the two years, he had demonstrated aggressive behaviour, a loss of school performance, stuttering of nails, and eyelash and eyebrow ablation. Last year, he was admitted to a psychiatric centre because of behavioural, memory, and psychiatric problems. He received

various treatments, including speech therapy, physical therapy, and psychotherapy. None of these measures was helpful and he continued the abnormal behaviour. For the last month, he suffered from epistaxis and easy bruising, for which, he was again referred to Mofid Children's Hospital. During admission, he showed photosensitivity and photophobia. On physical examination, his eyebrows and eyelashes were absent and he had no nails on fingers. He had oral ulcers, scant facial and body hair, multiple ecchymoses, and petechiae on his body. The laboratory findings revealed thrombocytopenia with positive titres of antinuclear antibodies (ANA), anti-double stranded DNA antibody, antiphospholipid antibody, and low titres of C3 and C4. There was neither anaemia nor leukopenia. The results of direct and indirect Coombs tests were negative. His bone marrow aspiration and coagulation profile were normal. Results of other blood tests were within normal limits or negative, including lupus anticoagulant, β 2-glycoprotein, anticardiolipin IgG and IgM Abs, anti-RO, anti-LA, anti-SM Ab, P & C-ANCA, VDRL, TSH, FT4, anti-T microsomal, antithyroglobulin, cryoglobulins, AntiHIV antibody hepatitis C antibodies, hepatitis B antigen, protein C activity, and protein S free. He had no evidence of uveitis or vasculitis and his brain MRI was normal.

His Karyotyping revealed 47 XXY, which is diagnostic for Klinefelter's syndrome (Fig. 1).

The patient fulfilled the ACR classification Criteria (revised 1997) for juvenile SLE (8). Therefore, he was treated with parenteral corticosteroids and cyclophosphamide pulse therapy. After two weeks of treatment, his neuropsychiatric symptoms and thrombocytopenia began to normalize.

Discussion

SLE is a chronic autoimmune disease characterized by multisystemic involvement and diverse manifestations (9). Central nervous system involvement remains a major cause of morbidity and mortality in these types of patients (10). The overall prevalence of major NPSLE varies among series. It ranges widely between 22% and 95% in children to reflect variable diagnostic criteria and the difficulty in defining psychiatric abnormalities as well as differences in selection of patients for study (1, 7, 13). ACR has developed a standardized nomenclature system that provides case definitions for neuropsychiatric syndromes in SLE (10, 12). In the only prospective study of NPSLE in children, nervous system manifestations were more common over a 6-year study period than glomerulonephritis (95% versus 55%) (14). Headaches occurred in 55%,

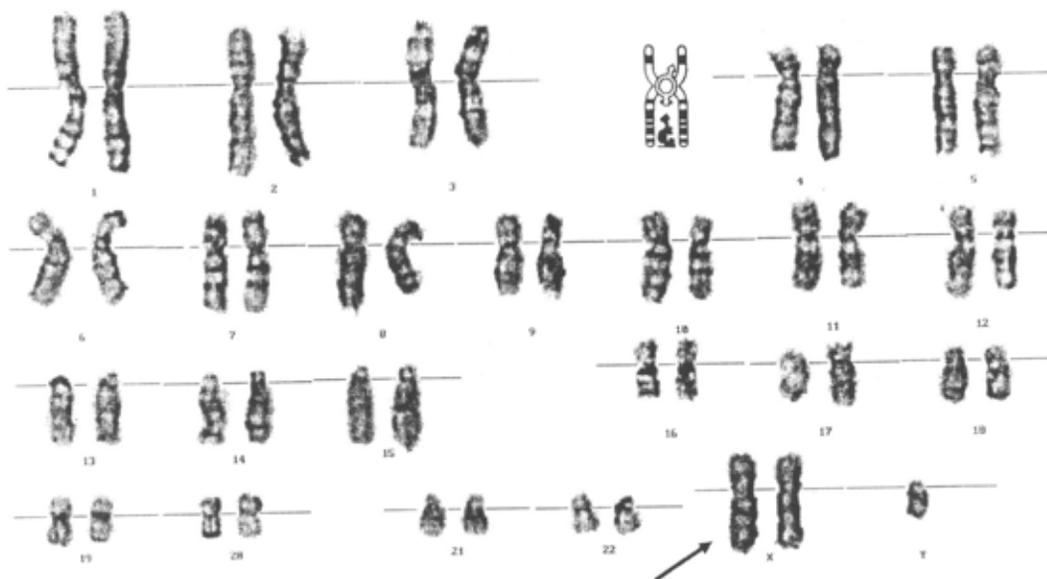

Fig 1. 10 metaphase spreads from a bone marrow sample and 15 metaphase spreads from peripheral blood sample were studied based on GTG technique at 400-450 band resolution, revealing 47-XXY pattern.

mood disorders in 57%, cognitive dysfunction in 55%, seizure disorders in 51%, acute confusional disorders in 35%, peripheral nervous system impairment in 15%, psychosis in 12%, and stroke in 12% (14). Another retrospective study of NPSLE in children found NPSLE manifestations to be common and occurred early in the course of the disease. However, these manifestations were not necessarily associated with disease activity outside the nervous system (15).

A direct pathogenic role of autoantibodies in NPSLE through induction of neural dysfunction, vasculopathy, and coagulopathy has been suggested (16). Karyotyping of our patient showed that he was 47-XXY. On the other hand, humoral and cellular immunity are enhanced in Klinefelter's syndrome, because of testosterone deficiency and increased levels of estradiol that enhance autoantibody production (17). It may be proposed that this is the possible reason of neuropsychiatric symptoms in this patient.

The presence of antiphospholipid antibodies was seen in 70% of children and the association of these antibodies with Klinefelter's syndrome is incorrigible (16, 17). Antibodies to phospholipids and phospholipid-binding proteins like β 2GP-1 can cause thrombosis and other antibody-mediated clinical manifestations, such as stroke (1, 16). However, much attention is currently directed at the potential role of anti-glutamate receptor antibodies in cognitive dysfunction and psychiatric disease in patients with SLE (1, 16, 18). Our patient showed high levels of anti-phospholipid antibodies (IgM = 35 u/dl and IgG = 56 u/dl) that may explain the headaches.

There are some reports of psychiatric manifestations from SLE before systemic presentation of it (19-20). Our patient had shown some psychiatric manifestations long before the appearance of the classic systemic presentation of SLE. However, the classic psychiatric treatments were not effective to remove his symptoms. His karyotyping was also in favour of Klinefelter's syndrome. Therefore, our patient's neuropsychiatric manifestations occurred because of Klinefelter's syndrome that was complicated by Lupus.

In conclusion, in paediatric patients with psychiatric disorders, such as psychosis, mood disorders, personality changes, or behavioural disorders,

especially in those who do not respond well to the classic psychiatric treatments, a diagnosis of SLE must be strongly considered.

References

1. Brey RL. Neuropsychiatric Lupus, clinical and imaging aspects. *Bullet NYU Hosp joint dis* 2007;65(3):194-9.
2. Yu CH, Lee MB, Tseng MM, Liao SC. Obsessive-Compulsive symptoms as a manifestation of neuropsychiatric SLE. *J Formus Med Assoc* 2008;107:68-72.
3. Harel L, Sandborg Ch, Lee T, Scheven E. Neuropsychiatric manifestations in paediatric SLE and association with antiphospholipid antibodies. *J Rheumatol* 2006;33:1873-7.
4. Bernatsky S, Clarke A, Gladman DD, Urowitz M, Fortin PR, Barr SG, et al. Mortality related to Cerebrovascular disease in SLE. *Lupus* 2006; 15:835-9.
5. Stern R, Fishman J, Brusman H, Kunkel HG. Systemic lupus erythematosus associated with Klinefelter's syndrome. *Arthritis Rheum* 1977; 20:18-22.
6. Paduch DA, Fine RG, Bolyakov AJ. New concepts in Klinefelter syndrome. *Curr Opin Urol* 2008 Nov;18(6):621-7.
7. Shiari R, Farivar S. juvenile systemic lupus erythematosus associated with Klinefelter's syndrome; A case report. *Rheumatol Clin* 2010;6:212-13.
8. Tan EM, Cohen AS, Fries JF, Masi AT, McShane DJ, Rothfield NF, et al. The 1982 revised criteria for the classification of systemic lupus erythematosus. *Arthritis Rheum* 1982;25:1271-7.
9. Karassa FB, Ioannidis JPA, Touloumi G, Boki KA, Moutsopoulos HM. Risk factors for CNS involvement in SLE. *Q J Med* 2000;93:169-74.
10. West SG. Neuropsychiatric lupus. *Rheum Dis Clin North Am* 1994;20:129-58.
11. Feinglass EJ, Arnett FC, Dorsch CA, Zizic TM, Stevens MB. Neuropsychiatric manifestation of SLE: Diagnosis, clinical spectrum and relationships to other features of the disease. *Medicine (Baltimore)* 1976;55:323-39.
12. Robert M, Sunitha R, Thulaseedharan NK. Neuropsychiatric manifestations of SLE: a study from south India. *Neurology India* 2006;54(1):75-77.

13. Sibbitt WL, Brandit JR, Johnson CR, Maldonado ME, Patel SR, Ford CC, et al. The incidence and prevalence of neuropsychiatric syndromes in paediatric onset SLE. *J Rheumatol* 2002;29:1536-42.
14. Yu HH, Lee JH, Wang LC, Yang YH, Chiang BL. Neuropsychiatric manifestations in paediatric SLE: a 20-year study. *Lupus* 2006;15:651-7.
15. Conti F, Alessandri C, Bompane D, Bombardieri M, Spinelli FR, Rusconi. Autoantibody profile in SLE with psychiatric manifestations: a role anti-endothelial-cell antibodies. *Arthritis Res Ther* 2004;6:366-72.
16. Greenwood DL, Gitlits VM, Alderuccio F, Sentry JW, Toh BH. Autoantibodies in NPSLE. *Autoimmunity* 2002;35:79-86.
17. Oktenli C, Yesilova A, Kocar IH, et al. Study of autoimmunity in Klinefelter's syndrome and idiopathic hypogonadotropic hypogonadism. *J Clin Immunol* 2002; 22:137-143.
18. Brey RL, Holliday SL, Saklad AR, Navarrete MG, Hermosillo-Romo D, Stallworth CL. Neuropsychiatric syndromes in Lupus: prevalence using standardized definitions. *Neurology* 2002;58:1214-20.
19. McLaurin EY, Holliday SL, Williams P, Brey R. Predictors of cognitive dysfunction in patients with SLE. *Neurology* 2005;64:297-303.
20. Ampelas JF, Wattiaux MJ, Van Amerongen AP. Psychiatric manifestations of SLE and Sjogren's syndrome. *Encephale* 2001;27(6):588-99.