CASE REPORT

Acute Necrotizing Encephalopathy of Childhood (ANEC): A Case Report

How to Cite This Article: Hassanzadeh Rad A, Aminzadeh V. Acute Necrotizing Encephalopathy of Childhood (ANEC): A Case Report. Iran J Child Neurol. Winter 2017; 11(1):75-77.

Afagh HASSANZADEH RAD MSc¹, Vahid AMINZADEH MD¹

Abstract

Keywords: Anec; Encephalopathy; Thalamus; Brain Stem

from Thaleghani Hospital, Ramian, Gorgan, northern Iran.

Introduction

Acute Necrotizing Encephalopathy of childhood (ANEC) is a specific type of encephalopathy reported initially by Mizughuchi from Japan in 1995 (1). It is commonly occurred in Japanese and Taiwanese population. It can be diagnosed by bilateral symmetrical lesion in thalami, brain stem, periventricular white matter, and cerebellum. It is most commonly located in brainstem & thalami (2) and occurs following viral infections. Neuropathologically, viral infections cause focal breakdown in blood brain barrier, which mentioned as Dysoria. Besides, ANEC can cause nonspecific changes in liver.

Acute Necrotizing Encephalopathy of childhood (ANEC) is a specific type of

encephalopathy. After viral infection, it can be diagnosed by bilateral symmetrical lesions predominantly observed in thalami & brainstem of infants & children. Although, it is commonly occurred in Japanese and Taiwanese population. The goal of this article is to report a rare case of ANEC in a 15 months old girl infant

Acute encephalopathy following viral infection with seizure & altered of consciousness, and absence of CSF pleocytosios with occasional increased level of protein are clinical characteristics of ANEC.

Bilateral symmrtical lesion in thalami, brainstem, periventricular white matter, putamen & cerebellum can be seen in brain MRI. Mild increase in the level of hepatic aminotransfrase with normal blood amonia can be noticed as its laboratory findings.

Clinicians should rule out other causes of encephalopaties including Reye syndrome, hemorrhagic shock encephalopathy syndrome, Leigh encephalopathy, organic academia, hypoxia, acute dessiminated encephalomyelitis, venus & arterial infarction in patients (3).

The goal of this article is to report a rare case of ANEC in north part of Iran.

Case report

A 15 months old girl infant from referred to Thaleghani Hospital, Ramian, Gorgan, northern Iran, by decreased level of consciousness & repeated convulsion & loss of motor & cognition. The patient had history of upper respiratory infection. Past medical history was unremarkable. Parents were not consanguish & family history

 Pediatrics Growth Disorders Research Center, School of Medicine, 17th
Shahrivar Hospital, Guilan University of Medical Sciences, Rasht, Iran

Corresponding Author: Aminzadeh V. MD Pediatric Growth Disorder Research Center, 17 Shahrivar Hospital, Shahid Siadati St, Rasht, Iran.

Tel: +98 1333369002 Mobile: +98 9122069314 Fax: +98 013133369061;

Email: AMINZADEH145@yahoo.com

Revised: 21-Dec- 2016 Last Revised: 9-March-2016 Accepted: 16-March-2016 of neurological disorders was negative. She weighed 12 kg and her head circumference was 48 cm. In mental status exam, she had no good response to environment, was irritable and had continuously upward gazing. Cranial nerve exam was normal. Deep tendon reflexes increased in upper and lower limbs & she had bilateral Babinsky sign. There was no focal neurological finding. In addition, CBC, metabolic screening and electrolyte were normal. Liver function tests were noted as mild increase in aminotransferase level.

In CSF exam, WBC:2, RBC:2, Glucose:80mg/dl, protein:40mg/dl were noted and all cultures were negative. According to the mentioned CSF analysis and culture and normal PCR for herpes, the encephalitis was ruled out.

In EEG, she had relative increase of slow wave activity. MRI showed increased signal in both thalami symmetrically (Figure 1& 2). Clinician started 20 mg/kg/d methylprednisolon for 3 d and continued by 400 mg/kg/d IVIG for 5 d as well as anticonvulsive drug with phenobarbital. Clinical condition became better, convulsion was stopped & motormilestone & cognition slowly progressed. After 3 months, she had good motor & cognitive ability.

Discussion

ANEC is a rare brain disorder that occurs after viral

infection reported predominantly from Far East especially from Japan & Taiwan. During 10 yr, 14 cases of ANEC were reported in Korean population (4).

Main features of the encephalopathy are previous normal development. The presented case had normal psychomotor and regression after viral infection. Differential diagnoses were encephalitis & meningitis but the case had normal CSF analysis and culture and normal PCR for herpes. Sometimes encephalitis can involve some area of brain symmetrically (7).

Japanese encephalitis can involve thalami bilatrally but the disease is endemic and is not symmetrical (as in ANEC) and other areas such as hypocamp, basal ganglia, substantia nigra, cerebellum and white matter also involved in Japanese encephalitis (8, 9).

Encephalopathy syndrome in hemorrhagic shock has high fever, kidney dysfunction and shock. EEG shows electrical storm (10). In Reye syndrome, history of aspirin consumption after viral infection especially influenza with liver &kidney dysfunction can be noted. In this case, there is normal (Arterial Blood Gas) ABG so organic academia is ruled out. With normal lactate, mitochondrial disease is also ruled out. In ADEM, there is no symmetrical lesion but patchy demyelization in white matter grey matter and junction is seen.

In conclusion, acute encephalopathy in a child with normal previous psychomotor milestone with normal

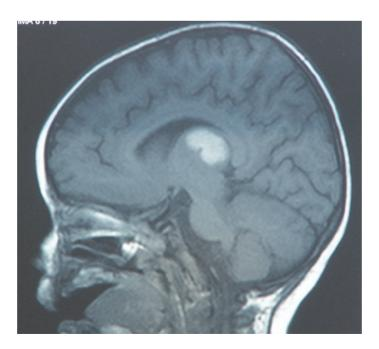

Fig 1. The sagittal view of brain MRI with hyper signal intensity lesion in both thalamus

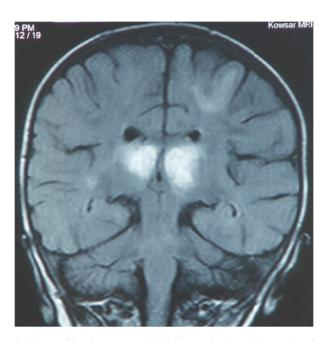

Fig 2. The coronal view of brain MRI with bilateral signal intensity in both thalamus

metabolic test & CSF exam and typical neurologic findings was due to ANEC in this report.

Acknowledgement

We acknowledge the cooperation of our colleagues and parents.

Author contributions

Miss Hassanzadeh Rad: conceptualized and designed the study, drafted the initial manuscript and reviewed and revised the manuscript.

Dr Aminzadeh: conceptualized and designed the study, coordinated and supervised data collection, drafted the initial manuscript and reviewed and revised the manuscript.

All authors agreed to be accountable for all aspects of the work in ensuring that questions related to the accuracy or integrity of any part of the work are appropriately investigated and resolved.

Conflict of Interest:

The authors declare that there is no conflict of interests.

References

1. Mizuguchi M, Mizuguchi M, Abe J, et al. Acute necrotising encephalopathy of childhood: a new syndrome

- presenting with multifocal, symmetric brain lesions. J Neurol, Neurosurg Psychiatr 1995;58(5):555-561.
- 2. Mizuguchi M. Acute necrotizing encephalopathy of childhood: a novel form of acute encephalopathy prevalent in Japan & Taiwan. Brain Dev 1997;19:81-82.
- Narra R, Mandapalli A, Kamaraju SK. Acute Necrotizing Encephalopathy in an Adult. J Clin Imag Sci 2015;5:20. doi:10.4103/2156-7514.156117.
- 4. Kim JH1, Kim IO, Lim MK, et al. Acute necrotizing encephalopathy in Korean infants and children: imaging findings and diverse clinical outcome. Korean J Radiol 2004 Jul-Sep;5(3):171-7.
- Salehiomran MR, Nooreddini H, Baghdadi F. Acute Necrotizing Encephalopathy of Childhood; A Case Report. Iran J Child Neurol 2013;7(2):51-54.
- Protheroe SM ,Mellor DH. Imaging in influenza A encephalitis. Arch Dis Child 1991;66:702-705.
- Barkovich AJ. Infections of the nervous system. Pediatic neuroimaging 3rd ed. Philadelphia: Lippincoot Williams &Wilkins, 2000:744-746.
- 8. Kumar S1, Misra UK, Kalita J, et al. MRI in Japanese encephalitis. Neuroradiology 1997:39:180-184.
- 9. Abe T1, Kojima K, Shoji H, et al. Japanese encephalitis. J MRI 1998;8:755-761.
- 10. Fenichel G. Clinical pediatric neurology; 4th ed. 2002:54