

Case Report

<http://journals.sbm.ac.ir/jpn>

A 15 Day Old Male Neonate with Dribbling

A 15 day old male neonate was referred to emergence room with dribbling. He was term and his birth weight was 3 kg. Prenatal ultrasonography done at 35th week of gestation reported a suspicious cystic lesion on left kidney with no hydronephrosis. At admission time, physical examination was normal. Ultrasonography of urinary system showed mild fullness in right kidney. The second ultrasonography at 2nd month of age showed mild fullness in right kidney, (APD=4mm) and the size of RT and left kidney was 42 and 46 mm respectively. Kidneys echo were normal, both of distal ureters were dilated, (7mm diameter). Increase bladder wall thickness and fine trabeculation was reported too. Antibiotic for UTI prophylaxis was administered. At third ultrasonography there was a cystic lesion with 7mm diameter in corpus cavernosum. Voiding cystourethrogram (VCUG) was done.



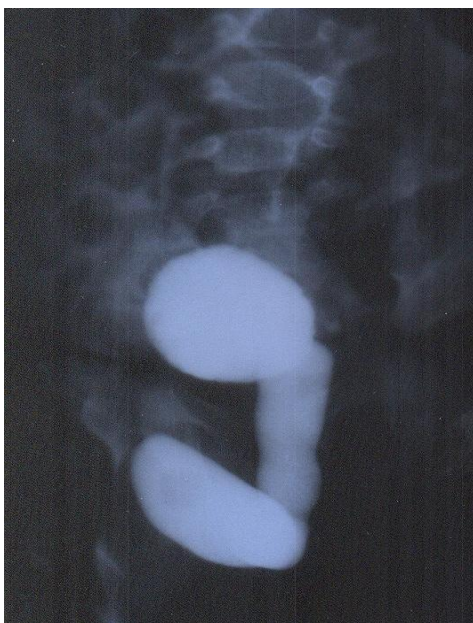

Answer