





Subcutaneous Reaction of Rat Tissues to Nanosilver Coated Gutta-Percha

Mohammad Ali Mozayeni^{*a*}, Omid Dianat^{*a*}, Shahin Tahvildari^{*b*}, Maryam Mozayani^{*c*}, Payam Paymanpour^{*a**}

<u>a</u> Department of Endodontics, Dental School, Shahid Beheshti University of Medical Sciences, Tehran, Iran; <u>b</u> Department of orthodontics, Shahid Sadoughi University of Medical Sciences, Yazd, Iran; <u>c</u> University at buffalo School of Dental Medicine, NY, USA

ARTICLE INFO	ABSTRACT
Article Type:	Introduction: Gutta-percha (GP), is a neutral and non-toxic material. The aim of this
Original Article	animal study was to compare the biocompatibility of nanosilver coated GP (NS-GP)
<i>Received</i> : 21 Sep 2015 <i>Revised</i> : 01 Jan 2016 <i>Accepted</i> : 15 Jan 2016	with conventional GP in subcutaneous tissues in a rat model. Methods and Materials: Conventional GP and NS-GP were subcutaneously implanted in the backs of 20 male Wistar rats ($n=10$). A control animal was assigned for each trial period. Ten animals
Doi: 10.22037/iej.2017.31	were sacrificed after 7 and 30 days and light microscopic evaluation of tissue reaction to NS-GP ($n=20$) and conventional GP ($n=20$) was accomplished. The Mann-Whitney U,
* <i>Corresponding author</i> : Payam Paymanpour, Dental School, Shahid Beheshti University of Medical Sciences, Tehran, Iran. <i>Tel</i> : +98-21 29902305 <i>E-mail</i> : Payam_Paymanpour@yahoo.com	Wilcoxon Signed Ranks, Fisher Exact, and McNemar tests were used for statistical analysis of the data. Results: After 7 days, inflammation was moderate and mild for NS-GP and conventional GP, respectively (P <0.001). After 30 days, no inflammation was discernible in conventional GP. However, mild inflammation was reported for NS-GP (P <0.001). Regarding inflammatory cell type, there was a significant difference between two experimental groups at both times (P <0.001). Conclusion: Inflammation decreased over time in both groups. Fibrous connective tissue, a representative of healing and control of inflammatory process, surrounded both test materials. NS-GP was biocompatible and might be a reasonable endodontic obturation material.
	Keywords: Gutta-Percha; Inflammation; Nanosilver Coated Gutta-Percha; Subcutaneous Connective Tissues

Introduction

The purpose of root canal treatment is to eliminate intracanal microorganisms and to fill the cleaned and shaped root canal spaces. An ideal impervious seal of the root canal space, is a primary goal for endodontic obturation materials that prevents coronal, apical, and lateral penetration of fluids and microorganism [1, 2].

Gutta-percha (GP) is the most widely used obturation material and considered as root filling material of choice. Interestingly, some investigators reported some levels of toxicity for GP [3, 4]. Because of the practical impossibility of thermal sterilization [5], nanosilver coating was suggested for adding antibacterial effects to GP. Significant antibacterial and antifungal properties against *S. Aureus, E. Coli, E. Faecalis* and *C. Albicans* as well as limited antimicrobial effects on *P. Aeruginosa* were reported for Nanosilver coated GP (NS-GP). However, conventional GP had no antimicrobial or a minimal effect at best [6].

Anti-bacterial and anti-fungal properties of endodontic obturation core materials is of critical importance because of a variety of factors including impossibility of thorough cleaning and shaping of root canal system and possible bacterial influx into an obturated root canal space following to coronal leakage or procedural endodontic mishaps [7]. Unfortunately, acquisition of the aforementioned characteristics may compromise biocompatibility of endodontic filling materials far beyond the tissue tolerance limits [8-10] that may prohibit or postpone periapical tissue healing if obturating materials pass through the apical foramen [11]. Until now, there has been no data on the biocompatibility of NS-GP. So, to make more accurate decision on the material use, the aim of this study was to compare biocompatibility of NS-GP with conventional GP in subcutaneous tissues in rat model.

Materials and Methods

The protocol of this study was approved by the Research Ethics Committee of Iranian Center for Endodontic Research, Shahid Beheshti Dental School, Tehran, Iran (Ethic code:125). Twenty male Wistar rats with approximate weight of 200±20 g were divided into two groups of 10 each. General anesthesia was obtained by using intramuscular injections of 0.5 g/100 mL of ketamine HCl (Ketaject; Phoenix Pharmaceutical, Inc, St Joseph, MO, USA) and Xylazine (AnaSed; Lloyd Laboratories Inc, Shenandoah, IA, USA). All procedures were performed under strict aseptic conditions. Dorsal region of each rat was shaved and disinfected with 0.12% chlorhexidine gluconate. In the surgical site, left and right skin incisions of equal sizes were made and subcutaneous pockets prepared by blunt dissection for receiving GP (Aria Dent, Tehran, Iran) or NS-GP (Iran Polymer and Petrochemical Institute, Tehran, Iran). The test materials were sterilized with ethylene oxide and were equal in size (30/0.02) and length (10 mm). Two animals were assigned as controls which had incisions made without placement of the test materials. For approximation of incisional wound edges 4-0 nylon sutures were used. The animals were sacrificed after 7 and 30 days with an anesthetic overdose. Implants and surrounding

tissues were carefully excised and transferred to 10% neutral buffered formalin (pH=7.4) for a 48-h fixation process. The solution was replenished after 24 h. After fixation, tissue samples were embedded in paraffin. Longitudinal serial sections of 5 to 7 µm were prepared and stained with Hematoxylin and Eosin (Figure 1). Light microscopic histologic evaluation (Leica DME, Leica Microsystems Inc., Buffalo, New York, USA) of the tissue sections was blindly accomplished by two independent and calibrated oral and maxillofacial pathologists. Inflammatory response was scored based on type and count of inflammatory cells (none=0, mild=1, moderate=2 and severe=3) [12]. Moreover, necrosis, abscess and fibrous connective tissue formation were recorded. Regarding the presence of different variables, four statistical analyses were used, namely Mann-Whitney U, Wilcoxon Signed Ranks, Fisher Exact, and McNemar's tests.

Results

Table1 and 2 show inflammatory reaction in experimental groups. After 7 days mild and moderate inflammation was observed in conventional GP and NS-GP, respectively. Mann-Whitney U test showed significant difference between two groups (P=0.001). While dominant type of inflammatory cells for conventional GP was lymphocyte and plasma cell, neutrophils and lymphocytes were prominent in NS-GP which indicated the acute inflammatory reaction to the latter (Figure 1). According to the Fisher Exact test, there was a statistically significant difference between inflammatory cell types between two materials (P=0.001).

After 30 days, no inflammatory reaction was detected in conventional GP. However, a mild inflammation was reported for NS-GP. Mann-Whitney U test showed a statistically significant difference between two groups (P=0.001). No inflammatory cell was detected in conventional GP. Lymphocyte

GPNS-GPP-valueDay 7 (degree/percent)Mild (100)Moderate (100)0.001Day 30 (degree/percent)None (100)Mild (100)0.001P value (degree/percent)0.0020.0020.002

Table1. Inflammatory reaction after 7 and 30 days in different experimental groups

Table 2. Inflammatory infiltration after 7 and 30 days in different experimental groups

	GP	NS-GP	P-value
Day 7	Lymphocyte, Plasma cell	Lymphocyte, Neutrophil	0.001
Day 30	-	Lymphocyte, Plasma cell	0.001
P value	0.002	0.002	

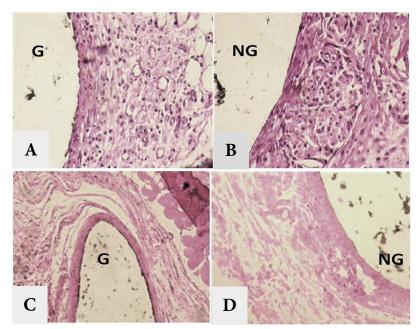

Figure 1. A and B)×400 view of subcutaneous tissues after 7 days; *C and D)*×200 view of subcutaneous tissues after 30 days. (G: gutta-percha; NG: nanosilver coated gutta-percha)

and plasma cell comprised the prominent cell types in immune cell infiltration of NS-GP (Figure 1). Fisher Exact test reported a significant difference in inflammatory cell types between two groups (P=0.001).

Conventional GP showed mild inflammation (including lymphocytes and plasma cells as key cellular components of inflammatory reaction) on the 7th day. However, after 30 days no inflammation (no presence of inflammatory cells) was reported for this group. Wilcoxon Signed Ranks test showed a statistically significant difference in inflammation rate between 7th day and 30th day (P=0.002). According to the McNemar test, a significant difference was shown in type of inflammatory cells between two periods (P=0.002).

Inflammatory reaction towards NS-GP was moderate (including neutrophils and lymphocytes) on the 7th day which turned into a mild type (mainly made up of lymphocytes and plasma cells) after 30 days. Wilcoxon Signed Ranks test showed a significant difference in inflammation rate between two trial periods (P=0.002). McNemar test showed that there was a statistically significant difference in the inflammatory cell types between two periods (P=0.002).

After 7 days, formation of granulation tissue and blood vessels was evident in both groups. However, the amount of this granulation tissue formation was greater in NS-GP. After 30 days, replacement of this granulation tissue by fibrous-collagenous connective tissue, a sign of healing, was reported in both groups.

Discussion

Root canal filling materials are dispensable part of contemporary endodontics. Obturation materials should meet toxicity and biocompatibility standards which are significant biologic aspects of clinical use. Although antimicrobial effects of root canal filling materials may have some merits of microorganism elimination, their unintended cytotoxicity can also be harmful to the host cellular populations. Limited antibacterial spectrum and concerns about antibiotic resistant bacterial strains impose limitations on intracanal use of antibiotics. Antiseptics such as silver are wide spectrum and because of nonspecific targeting at cellular processes, bacterial resistance is not a matter of importance [13, 14].

To date, GP is the most popular core root canal filling material. Physical, chemical and biologic properties have been reported for nanosilver particles (typically smaller than 100 nm and contain 20-15000 silver atoms). Ancient physicians believed that silver powder had a healing effect and anti-disease benefits [15]. One of its modern applications is to synthesize composites for use as antibacterial water filters [16]. There is an increasing use of silver as an efficacious antibacterial and antifungal agent in wound care products and medical devices [17-20].

Modern advances in nanotechnology eliminated the possibility of irreversible pigmentation of the skin and eyes through long-term exposure to silver [21]. High antimicrobial effect of nanosilver particles is the main reason for their application to reduce microbial colonization in dental implants, vascular devices and urinary catheters [22-25]. Activity of human mesenchymal cells and blood clotting effect were increased by nano-particles that may result in better wound healing [26, 27]. Today's silver base dressings are available in the forms of creams, foams, hydrogels, hydrocolloids, polymeric layers and meshes [14]. Nanotechnology advancements offer the opportunity to increase surface area interactions; the more the available surface area of nanosilver particles, the more antibacterial effects are anticipated. Bactericidal effects have been demonstrated for nanosilver particles of 5-50 nm [28].

Greulich *et al.* [26], evaluated biocompatibility of nanosilver particles and reaction of human mesenchymal cells (hMSCs) to these particles. Activation of hMSCs occurred at lower concentrations of 2.5 μ g and toxic effects appeared at higher concentrations of 5 μ g. They concluded that ascending concentration of nanosilver particles reduced proliferation and chemotaxis of hMSCs.

Shantiaee *et al.* [29] reported that the toxicity of NS-GP in L929 fibroblasts decreased over time. After 7 days, there was no statistically significant difference between NS-GP and conventional GP. Implantation of endodontic filling materials into the subcutaneous connective tissue in rats is considered a valid secondary screening test for biocompatibility [30-32]. The present study was conducted on rats which mimic human tissue reactions to the test materials more accurate than MTT assays.

In a study by Bodrumlu *et al.* [12], moderate and mild subcutaneous inflammation were reported for GP after 30 and 60 days, respectively. They reported an inverse relationship between inflammation rate and thickness of fibrous capsule. In the present study no inflammation was evident after 30 days. This difference may be because of different test materials and method of sterilization. In this study, inflammatory reaction decreased over time that supports the results of previous studies [12, 33, 34]. Eventually, mild inflammation was reported only for NS-GP. In addition, fibrous-collagenous tissue formed around inflammation area after 7 days which had thickened in both groups throughout the study.

Conclusion

After 7 days, inflammation rate and type of inflammatory cells differed between two groups. Nanosilver coated GP showed higher level of inflammation than conventional GP. After 30 days, conventional GP had no inflammation. However, nanosilver coated GP showed a mild inflammatory reaction. Both test materials were surrounded by fibrous connective tissue which represented a sign of healing. Nano-silver coated GP showed biocompatibility in subcutaneous connective tissues of rat.

Acknowledgment

The research for this paper was financially supported by the Iranian Center for Endodontic Research, Shahid Beheshti University of Medical Sciences, Tehran, Iran.

Conflict of Interest: 'None declared'.

References

- Scotti R, Tiozzo R, Parisi C, Croce MA, Baldissara P. Biocompatibility of various root canal filling materials ex vivo. Int Endod J. 2008;41(8):651-7.
- Eldeniz AU, Mustafa K, Orstavik D, Dahl JE. Cytotoxicity of new resin-, calcium hydroxide- and silicone-based root canal sealers on fibroblasts derived from human gingiva and L929 cell lines. Int Endod J. 2007;40(5):329-37.
- Ashraf H, Taherian A, Kerdar AN. Evaluation of cytotoxicity of two root canal filling materials by MTT assay. Aust Endod J. 2010;36(1):24-8.
- Moorer WR, Genet JM. Evidence for antibacterial activity of endodontic gutta-percha cones. Oral Surg Oral Med Oral Pathol. 1982;53(5):503-7.
- Gomes BP, Vianna ME, Matsumoto CU, Rossi Vde P, Zaia AA, Ferraz CC, Souza Filho FJ. Disinfection of gutta-percha cones with chlorhexidine and sodium hypochlorite. Oral Surg Oral Med Oral Pathol Oral Radiol Endod. 2005;100(4):512-7.
- 6. Dianat SO, Ataei M, inventors; Synthesis of nanosilver coated gutta-percha. Iran patent 56019. 2009 Jan.
- Zand V, Lotfi M, Aghbali A, Mesgariabbasi M, Janani M, Mokhtari H, Tehranchi P, Pakdel SM. Tissue Reaction and Biocompatibility of Implanted Mineral Trioxide Aggregate with Silver Nanoparticles in a Rat Model. Iran Endod J. 2016;11(1):13-6.
- Donadio M, Jiang J, Safavi KE, Zhu Q. Cytotoxicity evaluation of Activ GP and Resilon cones in vitro. Oral Surg Oral Med Oral Pathol Oral Radiol Endod. 2008;106(1):e76-9.
- Susini G, About I, Tran-Hung L, Camps J. Cytotoxicity of Epiphany and Resilon with a root model. Int Endod J. 2006;39(12):940-4.
- Javidi M, Zarei M, Omidi S, Ghorbani A, Gharechahi M, Shayani Rad M. Cytotoxicity of a New Nano Zinc-Oxide Eugenol Sealer on Murine Fibroblasts. Iran Endod J. 2015;10(4):231-5.
- 11. Szep S, Grumann L, Ronge K, Schriever A, Schultze M, Heidemann D. In vitro cytotoxicity of medicated and nonmedicated gutta-percha points in cultures of gingival fibroblasts. J Endod. 2003;29(1):36-40.
- Bodrumlu E, Muglali M, Sumer M, Guvenc T. The response of subcutaneous connective tissue to a new endodontic filling material. J Biomed Mater Res B Appl Biomater. 2008;84(2):463-7.
- 13. Zheng Z, Yin W, Zara JN, Li W, Kwak J, Mamidi R, Lee M, Siu RK, Ngo R, Wang J, Carpenter D, Zhang X, Wu B, Ting K, Soo C.

The use of BMP-2 coupled - Nanosilver-PLGA composite grafts to induce bone repair in grossly infected segmental defects. Biomaterials. 2010;31(35):9293-300.

- 14. Leaper DJ. Silver dressings: their role in wound management. Int Wound J. 2006;3(4):282-94.
- Lara HH, Garza-Treviño EN, Ixtepan-Turrent L, Singh DK. Silver nanoparticles are broad-spectrum bactericidal and virucidal compounds. Journal of nanobiotechnology. 2011;9(1):1.
- Jain P, Pradeep T. Potential of silver nanoparticle-coated polyurethane foam as an antibacterial water filter. Biotechnology and bioengineering. 2005;90(1):59-63.
- Kim JS, Kuk E, Yu KN, Kim J-H, Park SJ, Lee HJ, Kim SH, Park YK, Park YH, Hwang C-Y. Antimicrobial effects of silver nanoparticles. Nanomedicine: Nanotechnology, Biology and Medicine. 2007;3(1):95-101.
- Lara HH, Ayala-Núnez NV, Turrent LdCI, Padilla CR. Bactericidal effect of silver nanoparticles against multidrugresistant bacteria. World Journal of Microbiology and Biotechnology. 2010;26(4):615-21.
- Salata OV. Applications of nanoparticles in biology and medicine. Journal of nanobiotechnology. 2004;2(1):1.
- 20. Shahverdi AR, Fakhimi A, Shahverdi HR, Minaian S. Synthesis and effect of silver nanoparticles on the antibacterial activity of different antibiotics against Staphylococcus aureus and Escherichia coli. Nanomedicine: Nanotechnology, Biology and Medicine. 2007;3(2):168-71.
- Tian J, Wong KK, Ho CM, Lok CN, Yu WY, Che CM, Chiu JF, Tam PK. Topical delivery of silver nanoparticles promotes wound healing. ChemMedChem. 2007;2(1):129-36.
- Roe D, Karandikar B, Bonn-Savage N, Gibbins B, Roullet JB. Antimicrobial surface functionalization of plastic catheters by silver nanoparticles. J Antimicrob Chemother. 2008;61(4):869-76.
- 23. Cohen MS, Stern JM, Vanni AJ, Kelley RS, Baumgart E, Field D, Libertino JA, Summerhayes IC. In vitro analysis of a nanocrystalline silver-coated surgical mesh. Surg Infect (Larchmt). 2007;8(3):397-403.
- 24. Seymour C. Audit of catheter-associated UTI using silver alloycoated Foley catheters. Br J Nurs. 2006;15(11):598-603.
- 25. Hardes J, Ahrens H, Gebert C, Streitbuerger A, Buerger H, Erren M, Gunsel A, Wedemeyer C, Saxler G, Winkelmann W, Gosheger

G. Lack of toxicological side-effects in silver-coated megaprostheses in humans. Biomaterials. 2007;28(18):2869-75.

- Greulich C, Kittler S, Epple M, Muhr G, Koller M. Studies on the biocompatibility and the interaction of silver nanoparticles with human mesenchymal stem cells (hMSCs). Langenbecks Arch Surg. 2009;394(3):495-502.
- Madhumathi K, Sudheesh Kumar PT, Abhilash S, Sreeja V, Tamura H, Manzoor K, Nair SV, Jayakumar R. Development of novel chitin/nanosilver composite scaffolds for wound dressing applications. J Mater Sci Mater Med. 2010;21(2):807-13.
- Alt V, Bechert T, Steinrucke P, Wagener M, Seidel P, Dingeldein E, Domann E, Schnettler R. An in vitro assessment of the antibacterial properties and cytotoxicity of nanoparticulate silver bone cement. Biomaterials. 2004;25(18):4383-91.
- 29. Shantiaee Y, Dianat O, Mohammadkhani H, A. A. Cytotoxicity comparison of nanosilver coated gutta-percha with Guttaflow and normal gutta-percha on L929 fibroblast with MTT assay. Beheshti Univ Dent J. 2005;23:62-8.
- Olsson B, Sliwkowski A, Langeland K. Subcutaneous implantation for the biological evaluation of endodontic materials. J Endod. 1981;7(8):355-67.
- Modaresi J, Yavari SA, Dianat SO, Shahrabi S. A comparison of tissue reaction to MTA and an experimental root-end restorative material in rats. Aust Endod J. 2005;31(2):69-72.
- 32. Zmener O. Tissue response to a new methacrylate-based root canal sealer: preliminary observations in the subcutaneous connective tissue of rats. J Endod. 2004;30(5):348-51.
- 33. Onay EO, Ungor M, Ozdemir BH. In vivo evaluation of the biocompatibility of a new resin-based obturation system. Oral Surg Oral Med Oral Pathol Oral Radiol Endod. 2007;104(3):e60-6.
- 34. Belladonna FG, Calasans-Maia MD, Alves ATNN, Resende RFdB, Souza EM, Silva EJNL, Fidel SR, De-Deus G. Biocompatibility of a Self-adhesive Gutta-percha-based Material in Subcutaneous Tissue of Mice. J Endod. 2014;40(11):1869-73.

Please cite this paper as: Mozayeni MA, Dianat O, Tahvildari S, Mozayani M, Paymanpour P. Subcutaneous Reaction of Rat Tissues to Nanosilver Coated Gutta-Percha. Iran Endod J. 2017;12(2):157-61. Doi: 10.22037/iej.2017.31.